## **CASE PRESENTATION**

- Male 58 years old
- C/o Pain + weakness LT shoulder for long time / night pain
- deterioration with in last 3/months

O/E: Active: Elevation : 160°, Abduction: 150° External Rotation: 15° All movements with pain and severe weakness Weakness in empty can position + external rotation Satisfactory muscle strength of SCP (internal rotation/ pull of test)

Jobe: +, Haukin: +

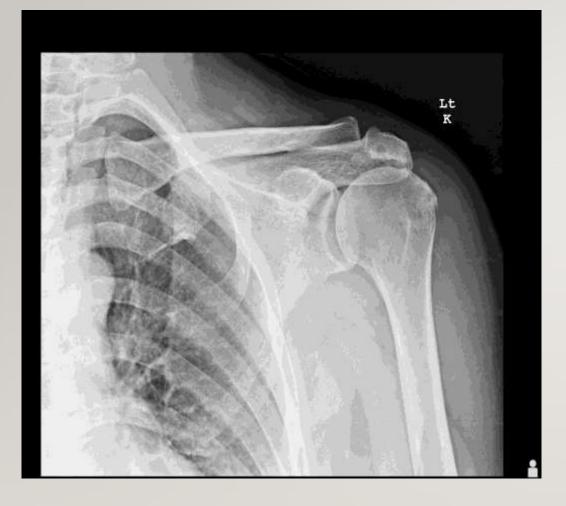

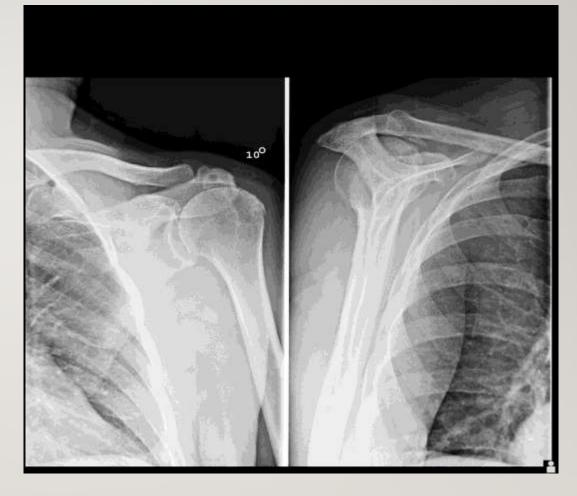



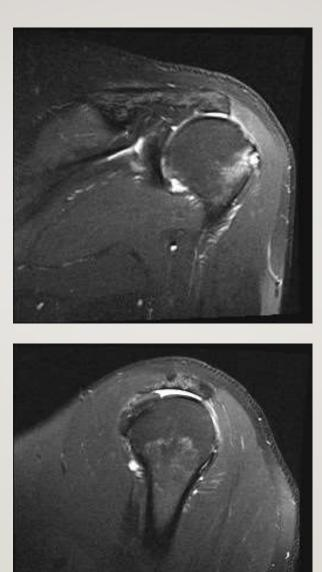

**Discussion:** 

#### SSP, SCP, IFS, Proximal migration

# **IN CONCLUSION**

58 YEARS OLD MALE WITH MASSIVE RETRACTED RC- TEAR AND PROXIMAL MIGRATION OF HUMERAL HEAD COMPLAINING OF PAIN, WEAKNESS

#### **TREATMENT OPTIONS:**

- I. Intentional neglected ?
- 2. Conservative Rx ?

- 3. Surgical ? What ? RC- Repair?
  - SAD Biceps tenotomy?
  - -- Balloon Interposition?
  - -- Superior capsular reconstruction?
- -- RTSA?

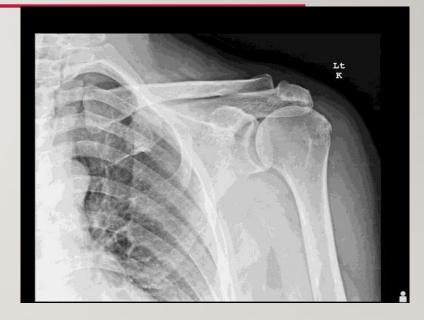

#### SUPERIOR CAPSULAR RECONSTRUCTION

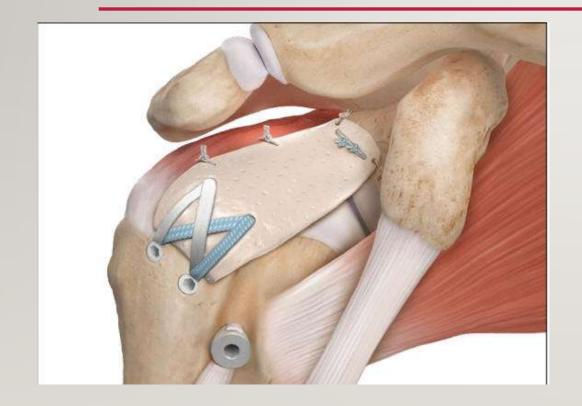

Biological Tissue interposition to hold down the humeral head to avoid Impingement, and to increase the deltoid fulcrum for better stabilization and improved movements

#### SUPERIOR CAPSULAR RECONSTRUCTION SURGICAL STEPS :

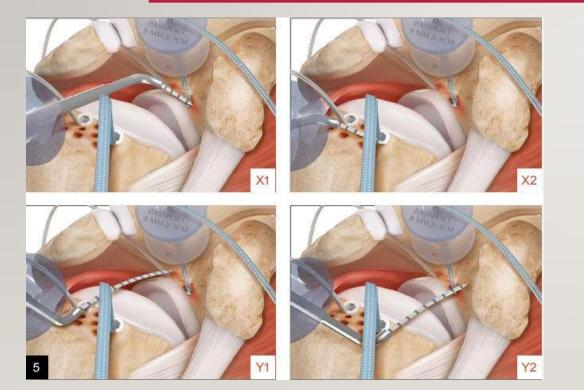

Implants: Fascia Lata Dermis implant Arthroflex: acellular dermal extracellular matrix \* DX Reinforcement matrix: dermal Extracellular Matrix created as a biomechanically strong and biocompatible scaffold



#### SUPERIOR CAPSULAR RECONSTRUCTION SURGICAL STEPS :

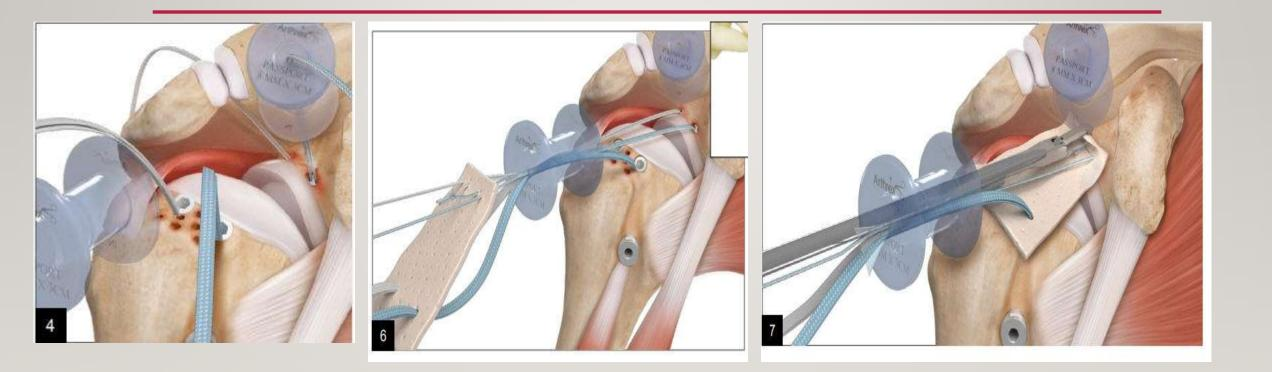

#### SURGICAL STEPS

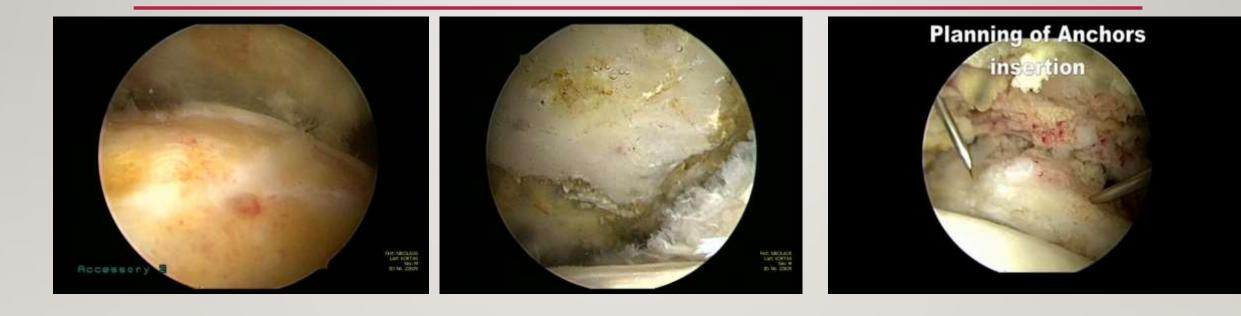

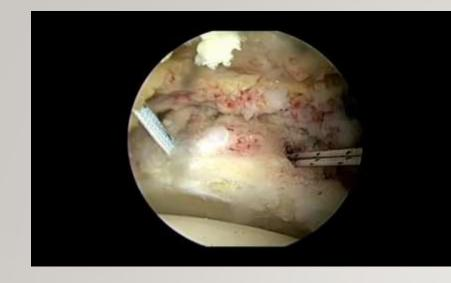

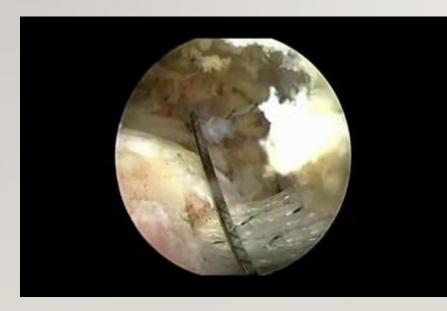

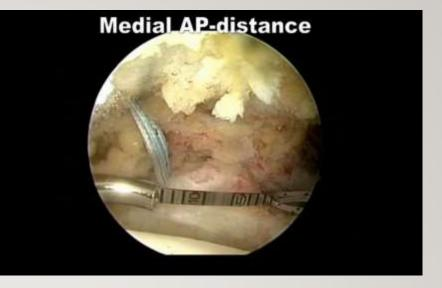

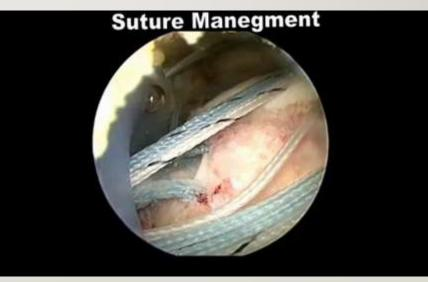

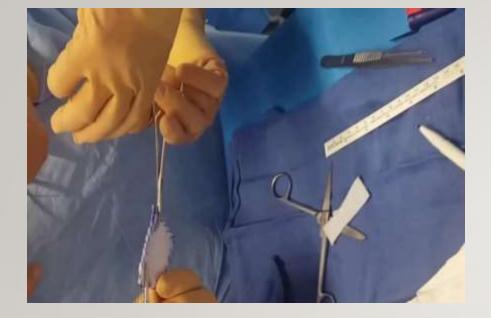

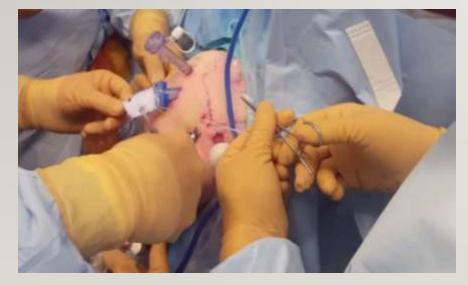

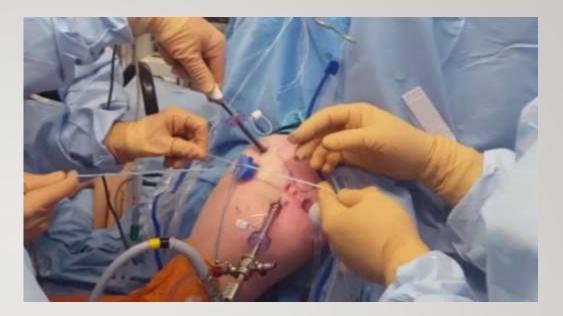

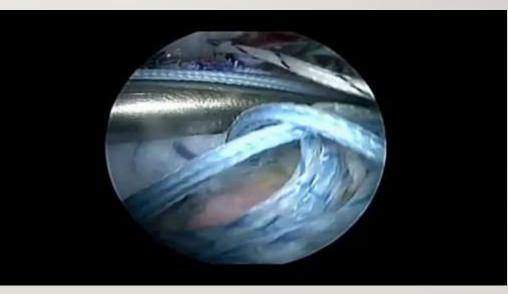

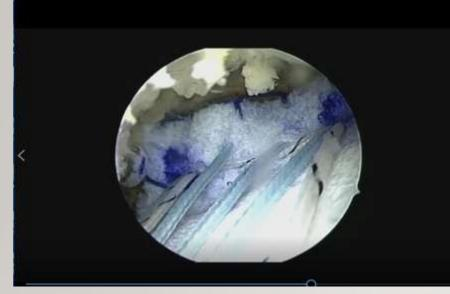

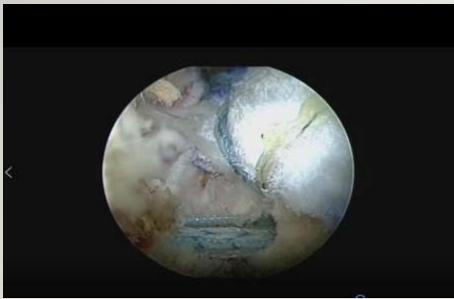

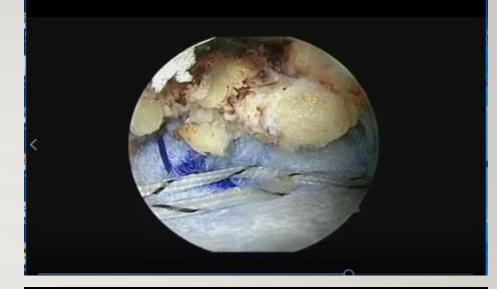

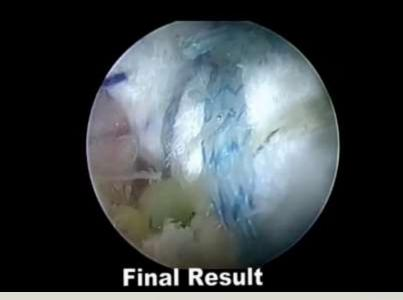

#### SUPERIOR CAPSULAR RECONSTRUCTION VIDEO (ΑΠΟΚΑΤΑΣΤΑΣΗ ΑΝΩ ΘΥΛΑΚΟΣΥΝΔΕΣΜΙΚΩΝ ΣΤΟΙΧΕΙΩΝ)

**Please click the following link to watch the video:** 

https://www.youtube.com/embed/be2jXh4ymSk

### 5 MONTHS POST OP

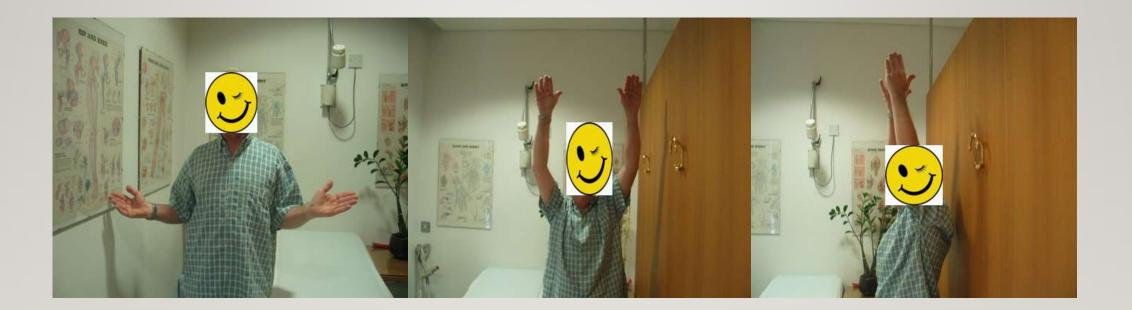

5/12 Post Op

For the post operative video please click the following link:

https://www.youtube.com/embed/UjL6dAHqtpE

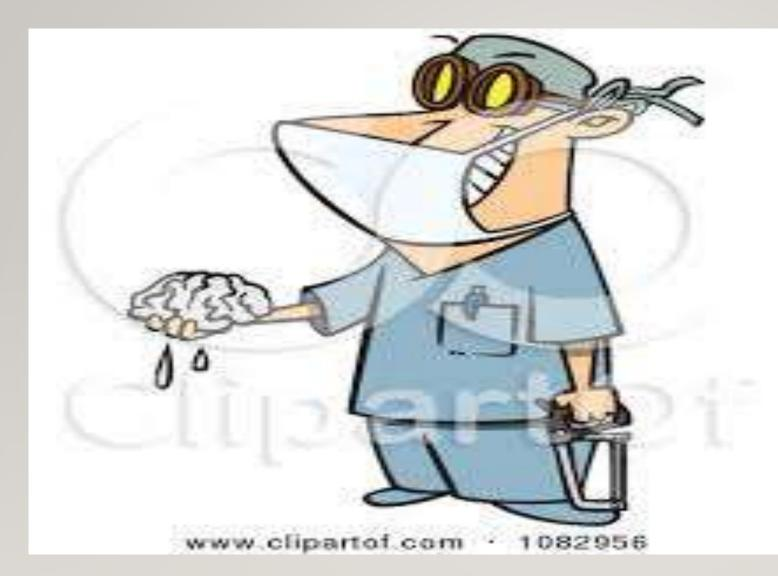

### Thank you